

# A Rare Cause of Tracheal Stenosis: Intratracheal Thyroid Tissue

Murdan Şimşek Veske<sup>1</sup>, Gülşah Günlüoğlu<sup>1</sup>, Pelin Pamir<sup>1</sup>, Merve Dilşad Gün<sup>1</sup>, Sinem Nedime Sökücü<sup>1</sup>, Halide Nur Ürer<sup>2</sup>

<sup>1</sup>Yedikule Chest Diseases and Thoracic Surgery Training and Research Hospital, Clinic of Chest Diseases, İstanbul, Turkey

# **Abstract**

Ectopic thyroid tissue (ETT) is a rare and usually asymptomatic congenital anomaly. The most common presentation is midline ectopic thyroid. In this case, a 55-year-old female treated for asthma due to dyspnea was diagnosed with stridor on physical examination. Mass that nearly obliterated the lumen of the trachea was observed on thoracic computed tomography. Diagnostic and therapeutic rigid bronchoscopy were performed. The pathological result of the biopsy was ETT. Ectopic intratracheal thyroid tissue is a rare cause of upper respiratory tract obstruction.

**Keywords:** Airway obstruction, ectopic thyroid, rigid bronchoscopy

#### INTRODUCTION

Ectopic thyroid tissue (ETT) is a rare and usually asymptomatic congenital anomaly. The embryological development of the thyroid gland begins on day 24 of fetal life as an epithelial proliferation in the foramen cecum (1). The thyroid tissue reaches its final position, i.e., in front of the trachea, during week 7 of fetal life. ETT occurs because of incomplete migration of the thyroid gland, which usually has a cervical or midline location. ETT usually causes hypothyroidism; dysphagia, dyspnea, and dysphonia is also frequently observed depending on the size of the mass (2).

In this article, we present a patient with intratracheal ETT who had previously undergone a thyroid operation and been treated for hypothyroidism. Radiological and endobronchial images were also acquired.

#### CASE PRESENTATION

A 55-year-old female non-smoker was admitted to our hospital in 2019 with progressively worsening dyspnea despite receiving treatment for her asthma in the previous year. The patient was

a homemaker with no history of allergy. She had undergone total thyroidectomy in 2015 followed by synthetic thyroxine replacement therapy. No obvious pathology was found on routine laboratory tests, including thyroid function tests and chest radiography. In the pulmonary function test, the forced expiratory volume in 1 second (FEV1) was 2.51 (117%), the forced vital capacity (FVC) was 3.01 (118%), and the FEV1/FVC ratio was 83%. An extra-thoracic airway obstruction was detected (Figure 1). A mass originating from the thyroid gland almost completely obliterating the tracheal lumen was also observed on thoracic computed tomography (CT), which was performed after stridor was detected during the physical examination (Figures 2, 3). Rigid bronchoscopy was performed for diagnostic and therapeutic purposes. Vegetative mass was observed, beginning 1 cm beyond the vocal cords and originating from the posterior wall; it had a broad base and narrowed the lumen by 90% (Figure 4). The mass was removed with a rigid bronchoscope after argon plasma coagulation. About 70% airway patency was achieved after cleaning the bronchial tree and there were no complications (Figure 5).



Address for Correspondence: Nurdan Şimşek Veske, Yedikule Chest Diseases and Thoracic Surgery Training and Research Hospital, Clinic of Chest Diseases, İstanbul, Turkey

Phone: +90 212 409 02 00 E-mail: nrdnsimsek@gmail.com ORCID ID: orcid.org/0000-0001-6817-3416

Cite this article as: Şimşek Veske N, Günlüoğlu G, Pamir P, Gün MD, Sökücü SN, Ürer HN. A Rare Cause of Tracheal Stenosis: Intratracheal Thyroid Tissue. Eur Arch Med Res 2022;38(2):149-151

©Copyright 2022 by the University of Health Sciences Turkey, Prof. Dr. Cemil Taşcıoğlu City Hospital European Archives of Medical Research published by Galenos Publishing House.

**Received:** 25.09.2021

**Accepted:** 31.03.2022

<sup>&</sup>lt;sup>2</sup>Yedikule Chest Diseases and Thoracic Surgery Training and Research Hospital, Clinic of Pathology, İstanbul, Turkey

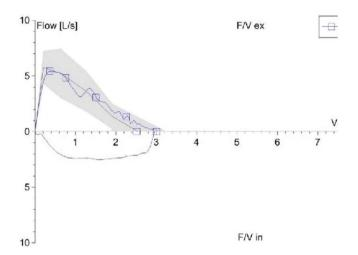

Figure 1. Extrathoracic airway obstruction on pulmonary function test

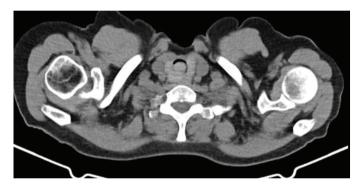

**Figure 2.** A mass obstructing the lumen of the trachea on thoracic CT CT: Computed tomography

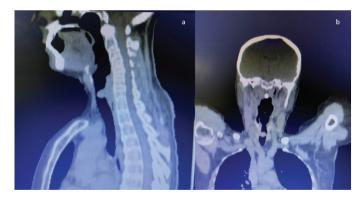

**Figure 3.** In sagittal and coronal multiplanar reconstruction images, a lesion, which is protruding posteriorly into the lumen, is observed in the cervical part of the trachea. (a: Sagittal, b: Coronal)

Biopsy revealed thyroid tissue containing benign follicular structures (Figure 6). The patient had undergone transplantation due to previous thyroid surgery. An endobronchial stent was unsuitable because the endobronchial lesion was very close to the vocal cords. Control fiberoptic bronchoscopy showed that the lesion had not progressed after 3 months and the tracheal opening was sufficient.

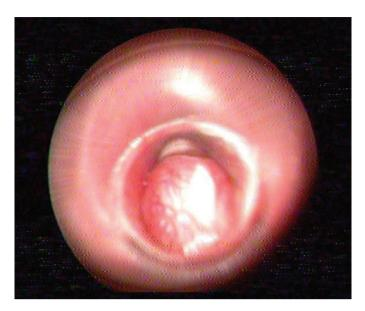

**Figure 4.** Endotracheal vegetative mass APC: Argon plasma coagulation

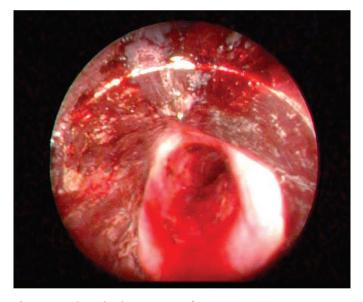

**Figure 5.** Endotracheal appearance after APC APC: Argon plasma coagulation

# DISCUSSION

Ectopic intratracheal thyroid tissue is an extremely rare condition that usually presents as a broad-based submucosal mass in the lateral subglottic or upper tracheal wall (3-5). This type of mass is asymptomatic until it causes airway damage. Dyspnea is the most common symptom. A history of total thyroidectomy, as in this case, or goiter should be considered to indicate the possibility of intratracheal mass. As in our patient, signs of airway obstruction may be confused with asthma and delay the diagnosis (6).

Ultrasonography is the first-choice examination and diagnosis can be confirmed by thyroid scintigraphy. CT and magnetic

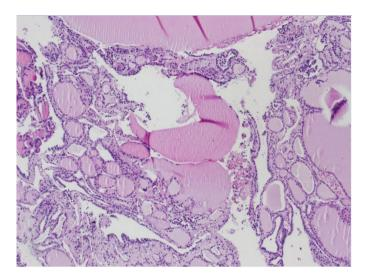

**Figure 6.** Thyroid tissue containing benign follicle structures, hematoxylin and eosin stain, x10

resonance imaging can also be performed depending on the situation. Masses situated high in the trachea can often be seen with an indirect laryngoscope. Direct laryngoscopy and bronchoscopy allowed for accurate identification of the mass in this case, and the diagnosis was confirmed by biopsy.

Treatment depends on the extent of the ectopic tissue, symptoms, patient characteristics, location, and laboratory values; treatment varies but includes suppression, surgical excision, and radioactive iodine therapy (2). In this study, as respiratory failure developed due to airway obstruction, the lesion was completely excised with a rigid bronchoscope for diagnosis and treatment. The symptoms completely regressed and total excision could be performed. No pathology was observed on CT scans at the 1-year follow-up, although thyroid scintigraphy is a more sensitive modality.

# CONCLUSION

Intratracheal ETT is an extremely rare condition and the symptoms can be confused with asthma. The diagnosis should

be made on the basis of symptoms; interventional pulmonology has utility for both diagnosis and treatment of symptomatic patients.

#### **Ethics**

**Informed Consent:** Informed consent form was obtained from the patient.

**Peer-review:** Externally and internally peer-reviewed.

#### **Authorship Contributions**

Surgical and Medical Practices: S.N.S., H.N.Ü., Concept: N.Ş.V., G.G., P.P., Design: N.Ş.V., G.G., P.P., M.D.G., S.N.S., H.N.Ü., Data Collection or Processing: N.Ş.V., P.P., M.D.G., H.N.Ü., Analysis or Interpretation: N.Ş.V., G.G., P.P., M.D.G., S.N.S., H.N.Ü., Literature Search: N.Ş.V., P.P., M.D.G., Writing: N.Ş.V., P.P.

**Conflict of Interest:** No conflict of interest was declared by the authors.

**Financial Disclosure:** The authors declared that this study received no financial support.

# **REFERENCES**

- Chawla M, Kumar R, Malhotra A. Dual ectopic thyroid: case series and review of the literature. Clin Nucl Med 2007:32:1-5.
- 2. Yoon JS, Won KC, Cho IH, Lee JT, Lee HW. Clinical characteristics of an ectopic thyroid in Korea. Thyroid 2007;17:1117-21.
- Myers EN, Pantangco IP Jr. Intratracheal thyroid. Laryngoscope 1975;85:1833-40.
- 4. Bone RC, Biller HF, Irwin TM. Intralaryngotracheal thyroid. Ann Otol Rhinol Laryngol 1972;81:424-8.
- Noyek AM, Friedberg J. Thyroglossal duct and ectopic thyroid disorders. Otolaryngol Clin North Am 1981;14:187-201.
- 6. Cooper TV. A case of aberrant thyroid tissue in the trachea. J Clin Pathol 1950;3:48-50.